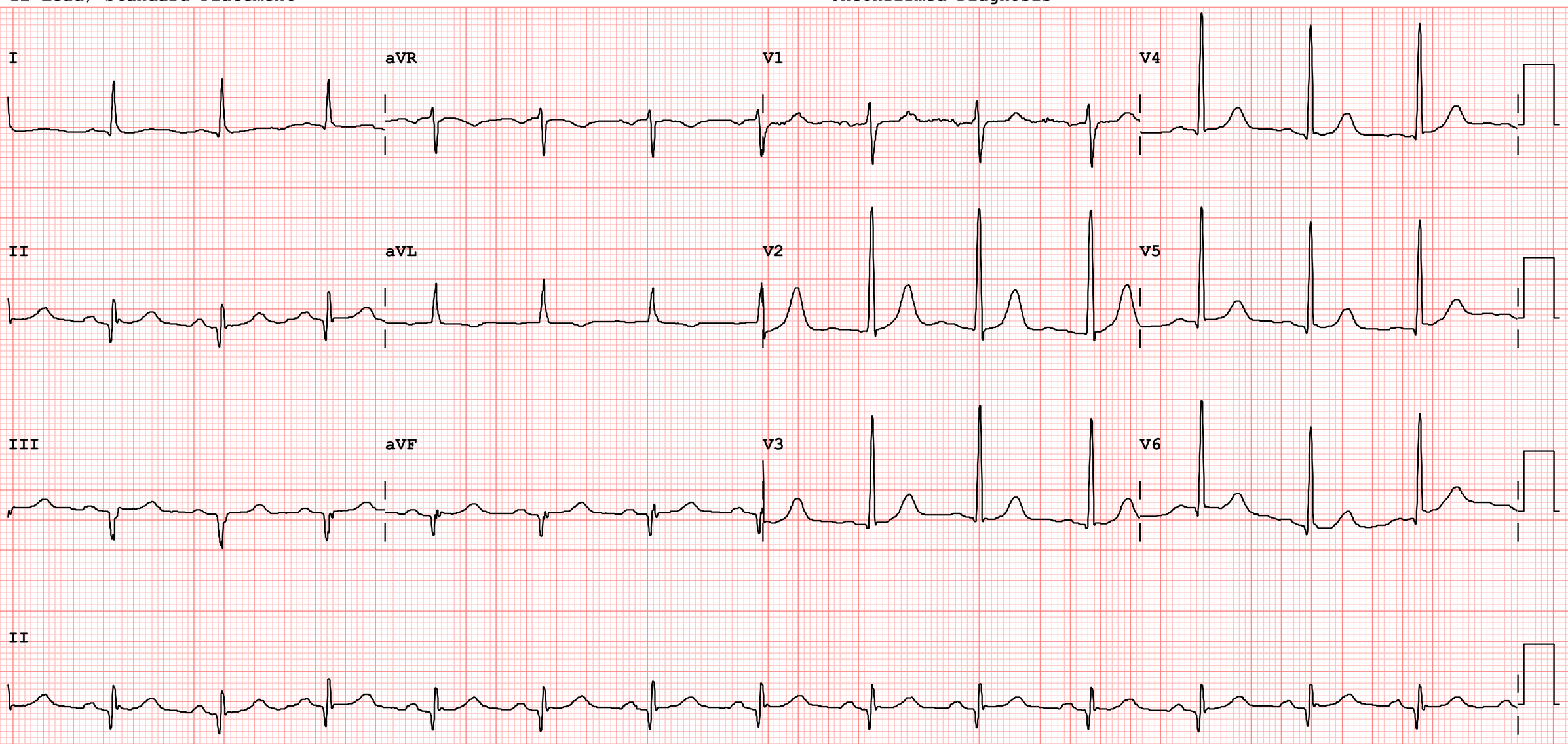
VELPULA GATTAIAH 04/09/2021 12:51:59

67 Years Male SRINIVASA HEART CENTRE,HNK,WGL.

Rate	83	. SINUS RHYTHM.....normal P axis, V-rate 50- 99
RR	723	. ABNORMAL R-WAVE PROGRESSION, EARLY TRANSITION.....QRS area>0 in V2
PR	166	. INFERIOR INFARCT, OLD.....Q >35mS, II III aVF
QRSD	89	
QT	384	
QTcB	452	
QTcF	428	
--AXIS--		
P	66	
QRS	-22	
T	76	

- ABNORMAL ECG -

12 Lead; Standard Placement Unconfirmed Diagnosis



Device: Speed: 25 mm/sec Limb: 10 mm/mV Chest: 10.0 mm/mV F 60~ 0.15-150 Hz 100B CL P?